Neurospine 2019;16(3):421-434. https://doi.org/10.14245/ns.1938274.137



WORLD FEDERATION OF NEUROSURGICAL SOCIETIES

Review Article

Corresponding Author

Se-Hoon Kim https://orcid.org/0000-0002-1716-1375

Department of Neurosurgery, Korea University Ansan Hospital, Korea University Medical Center, 123 Jeokgeumro, Danwon-gu, Ansan 15355, Korea Tel: +82-31-412-5050 Fax: +82-31-412-5054 E-mail: sean1049@gmail.com

Received: July 27, 2019 Revised: August 27, 2019 Accepted: September 15, 2019



This is an Open Access article distributed under the terms of the Creative Commons Attribution Non-Commercial License (http://creative.commons.org/licenses/by-nc/4.0/) which permits unrestricted non-commercial use, distribution, and reproduction in any medium, provided the original work is properly cited.

Copyright © 2019 by the Korean Spinal Neurosurgery Society



Posterior Surgical Techniques for Cervical Spondylotic Myelopathy: WFNS Spine Committee Recommendations

Abdul Hafid Bajamal¹, Se-Hoon Kim², Mohammad Reza Arifianto¹, Muhammad Faris¹, Eko Agus Subagio¹, Ben Roitberg³, Inyang Udo-Inyang³, Jonathan Belding³, Mehmet Zileli⁴, Jutty K.B.C. Parthiban⁵; World Federation of Neurosurgical Societies (WFNS) Spine Committee

¹Department of Neurosurgery, Dr. Soetomo Academic General Hospital, Airlangga University, Surabaya, Indonesia

²Department of Neurosurgery, Korea University Ansan Hospital, Ansan, Korea

³Department of Neurosurgery, MetroHealth Medical Center, Case Western Reserve University, Cleveland, OH, USA

⁴Department of Neurosurgery, Ege University Faculty of Medicine, Izmir, Turkey

⁵Department of Neurosurgery, Kovai Medical Center and Hospital, Coimbatore, India

Objective: This study was conducted to determine and recommend the most up-to-date information on the indications, complications, and outcomes of posterior surgical treatments for cervical spondylotic myelopathy (CSM) on the basis of a literature review.

Methods: A comprehensive literature search was performed, using the MEDLINE (PubMed), the Cochrane Register of Controlled Trials, and Web of Science databases, for peer-reviewed articles published in English during the last 10 years.

Results: Posterior techniques, which include laminectomy alone, laminectomy with fusion, and laminoplasty, are often used in patients with involvement of 3 or more levels. Posterior decompression for CSM is effective for improving patients' neurological function. Complications resulting from posterior cervical spine surgery include injury to the spinal cord and nerve roots, complications related to posterior screw fixation or instrumentation, C5 palsy, spring-back closure of lamina, and postlaminectomy kyphosis.

Conclusion: It is necessary to consider multiple factors when deciding on the appropriate operation for a particular patient. Surgeons need to tailor preoperative discussions to ensure that patients are aware of these facts. Further research is needed on the cost-to-benefit analysis of various surgical approaches, the comparative efficacy of surgical approaches using various techniques, and long-term outcomes, as current knowledge is deficient in this regard.

Keywords: Cervical spondylosis, Compressive myelopathy, Laminoplasty, Laminectomy, Complications, Outcomes assessment

INTRODUCTION

Cervical spondylotic myelopathy (CSM) is a degenerative disease that causes compression of the spinal cord structure, posing major problems and resulting in daily dysfunction.¹ The

lesions can be complete or incomplete; therefore, the clinical symptoms can vary, but generally involve the onset of cervical radiculopathy or myelopathy.

The biomechanical dynamic factors involved in normal cervical vertebral motion can exacerbate spinal cord injuries trig-

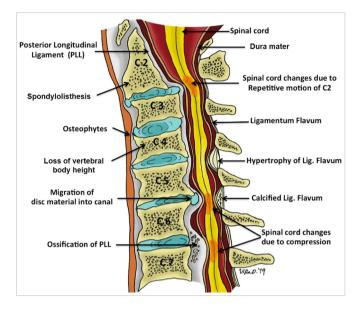

Fig. 1. Illustration of the anatomical changes in degenerative cervical myelopathy.²⁻⁴

gered by direct static compression, especially if the patient has other related diseases such as poor bone density, tumors, or trauma.¹ In some definitions, degenerative cervical myelopathy includes CSM, ossification of the posterior longitudinal ligament (OPLL), ossification of ligamentum flavum, and degenerative disc disease (Fig. 1).²⁻⁴

Wu et al.⁵ reported that the incidence of CSM was proportional to age and higher in men, with an overall prevalence of 4.04 per 100,000 annual hospitalizations. Boogaarts and Bartels⁶ stated that the prevalence of CSM was 1.60 per 100,000 in the Netherlands. Nouri et al.² reported that the prevalence of CSM was 4.1–60.5 per 100,000 per year in the North American region. Furthermore, the most common co-symptom was tetraparesis or paraparesis.^{7,8}

This study was performed by the World Federation of Neurosurgical Societies (WFNS) Spine Committee, with the goal of determining and recommending the most up-to-date information on the indications, complications, and success rate of posterior surgical treatments for CSM on the basis of a literature review.

METHODS

A comprehensive literature search and analysis was performed with the search terms "cervical spondylotic myelopathy," "ossification of posterior longitudinal ligament," "laminoplasty," "laminectomy," and "cervical laminectomy and fusion" in the MED- LINE (PubMed), the Cochrane Register of Controlled Trials, and Web of Science databases for peer-reviewed articles published in English during the last 10 years. Articles relevant for the purpose of this review were selected by the authors if they included 50 patients or more in the study and lacked heterogeneity in the pathology for which posterior surgery was done. Articles were then reviewed for scholarly integrity and then synthesized into a broader understanding. This review is not a systematic review or a meta-analysis, but an overview of the available relevant literature. The senior author's experience with posterior techniques for CSM was also taken into account.

RATIONALE FOR SELECTION OF THE SURGICAL APPROACH

Operative action is chosen if the symptoms of CSM significantly disturb the patient. Surgery is the main choice for patients with increasingly severe myelopathy symptoms, including imbalance and loss of hand dexterity. Operative management in CSM patients aims to decompress the spinal cord, restore sagittal alignment, and stabilize the spine. The options for treatment available to a spine surgeon consist of both anterior and posterior approaches. Spine surgeons consider several factors, namely: (1) sagittal curvature, (2) location of the compressive pathology, (3) the number of levels involved, and (4) the patient's comorbidities.⁹ Additional factors affecting the choice of the anterior versus posterior approach include the extent of ventral compression (K-line +/-)^{10,11} and the presence of radiculopathy pain, numbness, or weakness.

The anterior, posterior, and combined approaches have advantages and disadvantages specific to each case of CSM. Debates continue regarding the optimal approach for handling multilevel CSM. The anterior approach is considered to be advantageous in several contexts involving disc herniation, osteophytes, and OPLL; furthermore, it minimizes postoperative pain. The anterior approach is also commonly performed for CSM with kyphotic lesions. However, several studies have stated that the posterior approach can be considered for multilevel CSM. Rhee and Basra.¹² proposed such an algorithm, as shown below (Fig. 2).

Anterior decompression with graft placement and fusion is preferred in cases of CSM with a straightened spine or kyphotic cases with compression at fewer than 3 levels. This procedure is done to relieve pressure in the nerve and/or spinal cord and to relieve symptoms caused by the compressed nerves. The anterior approach is also considered to be effective in reducing the

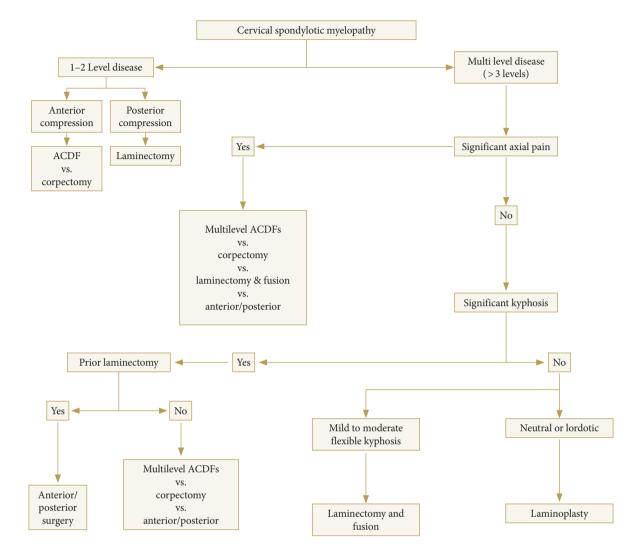

Fig. 2. General guidelines for the surgical management of cervical spondylotic myelopathy.¹² ACDF, anterior cervical discectomy and fusion.

clinical presentation of concomitant cervical radiculopathy and anterior midline and/or paramedian compressive pathology. However, posterior decompression is preferred for the treatment of cervical lordosis involving more than 3 levels of compression, and when posterior ligamentous hypertrophy and ossification contribute most to the compressive pathology.¹³

Posterior approach techniques consist of laminectomy alone, laminectomy with fusion, and laminoplasty, and are often used in patients with 3 or more levels involved.

ANTERIOR CERVICAL SURGICAL APPROACH

As shown in Table 1¹⁴ and Table 2,¹⁴ the anterior approach is preferred in disorders involving one or 2 vertebral bodies. The

anterior approach enables better correction of cervical lordosis than the posterior approach. This is hypothesized to be because the anterior approach allows adjustment of the cervical angle with graft placement. The anterior approach also yielded a better postoperative Japanese Orthopedic Association (JOA) score, indicating that the anterior approach was able to provide better postoperative neural function in the first 5 years.¹⁵ However, additional similar studies with longer follow-up periods are needed. Some of the advantages of the anterior approach are direct decompression, stabilization in the arthrodesis, and the ability to provide axial lengthening of the spinal column. Some effects that may arise in the anterior approach include graft complications such as dislodgement, the need for postoperative bracing limitation, and loss of motion.¹⁶⁻²⁰

Affecting factor	Preferred approach		
Sagittal alignment			
Kyphosis	Fixed: anterior Flexible: anterior or posterior with fusion		
Neutral or lordotic	Posterior (laminoplasty)		
Levels involved			
≥3	Posterior (laminoplasty)		
≤2	Anterior		
Age			
Elderly	Posterior		
Young	Anterior		
Preoperative pain			
Moderate to high	Anterior or posterior with fusion		
None to low	Posterior (laminoplasty) or anterior		
Instability			
Yes	Anterior or posterior with fusion		
No	Posterior (laminoplasty) or anterior		

Table	1. Factors	that	promote	one ap	proach	over	another ¹⁴

POSTERIOR CERVICAL SURGICAL APPROACH

Surgeons have a choice of standard laminectomy alone or skip laminectomy, which involves the preservation of key posterior muscle attachments and the selective removal of partial laminae; laminoplasty and its multiple variations; and laminectomy with fusion and stabilization, for example by subaxial lateral mass screws. The comparative efficacy of the most common approaches—posterior laminoplasty versus laminectomy with posterior spinal fusion—remains unclear.

1. Laminectomy Alone

Laminectomy involves surgical removal and removal of the spinal lamina. Laminectomy is the most common surgical procedure for managing CSM. Several recent studies have reported that laminectomy can provide an improvement of postoperative JOA scores and a cure rate of more than 50%. Jain et al.²¹ stated that younger age (<57 years), early onset of symptoms (<4 months), and high preoperative JOA score (>10) predict better neurological outcomes for CSM. We must stress that laminectomy tends to reduce the cervical lordotic angle.²¹ Laminectomy alone is not recommended for children or for people who already have a kyphotic curve in the cervical spine. Generally, laminectomy has been recommended for patients with cervical canal stenosis, multilevel CSM (>2), compression due

to ligamentum flavum, and multilevel OPLL. However, in the last decade standalone laminectomy has been abandoned due to several complications such as postoperative kyphosis, indirect decompression, late instability, nerve root damage, and bowel disorders.²¹ An alternative method, myoarchitectonic spinolaminoplasty, which preserves all of the nuchal muscles and reconstitutes all of the musculoskeletal couplings to the posterior elements of the vertebrae, was proposed as an effective way to preserve the volume and function of the nuchal musculature while minimizing postoperative musculoskeletal complaints.²²

2. Laminectomy With Fusion

Laminectomy with fusion is performed to stabilize the residual structure in order to prevent complications of standalone laminectomy, such as kyphosis. Fusion can be done between vertebral bodies (known as interbody or anterior fusion), to the bone lamina (posterior fusion), to the transverse process (posterolateral fusion), or using a combination of these fusion techniques.²³ Some popular techniques for posterior cervical fixation, such as lay grafts, spinous process wiring, facet wiring, and Halifax interlaminar clamps, cannot be used after laminectomy. Lateral mass fusion techniques using polyaxial screw-rod constructs have been the treatment of choice after laminectomy for many years.

Although there is a cervical pedicle screw fixation technique, it is still not widely applied because it requires preoperative axial computed tomography (CT) evaluation and navigation guidance to achieve safe screw placement.²³ Indications for laminectomy with fusion are multilevel cervical stenotic myelopathy (\geq 3-level disease) with preserved cervical lordosis or cases with signs of instability.¹⁴ Patients with flexible kyphosis may also undergo laminectomy and fusion surgery.

Fusion has several advantages; for instance, it can prevent the occurrence of postlaminectomy kyphosis and can improve instability if the patient has undergone a previous laminectomy. Fusion can also reduce repetitive microtrauma effects. Some studies have also reported good results of laminectomy with fusion in patients with lower axial pain. In multilevel disease with neutral cervical alignment or patients with reducible cervical kyphosis, this procedure is an attractive alternative to standalone laminectomy or laminoplasty.^{12,23}

3. Laminoplasty

Laminoplasty procedures were first introduced by Japanese spine surgeons in the 1970s, and continue to be developed.²⁴

Approach	Indications	Contraindications	Advantages	Disadvantages
ACDF	 Anterior pathology Kyphosis < 3 Levels 	 Chin on chest deformity Aberrant vertebral artery Previous iatrogenic laryngeal nerve injury on contralateral side 	 Less postoperative pain Lower infection rate Ability to correct kyphosis 	 Bone graft complication Swallowing difficulty or hoarseness Dysphagia Esophagus perforation Pseudarthrosis
Corpectomy	• Circumferential decompression of the ventral cervical spinal cord	 Severe osteoporosis Multilevel (> 3) Chin on chest deformity Aberrant vertebral artery Previous iatrogenic laryngeal nerve injury on contralateral side 	 More extensive decompression Fewer graft surfaces to fuse Can be combined with ACDF 	In addition to complications of ACDF: • Vertebral artery injury • Dural tear • Adjacent segment degeneration • Greater blood loss • Longer operative time
Laminectomy alone	Posterior pathologyNeutral to lordosis	 Inability to tolerate prone position Active posterior infection Chin on chest deformity Cervical kyphosis 	• Direct approach	 Delayed postoperative kyphosis C5 radiculopathy Dural tear
Laminectomy and fusion	Posterior pathologyMultilevel CSM	 Inability to tolerate prone position Active posterior infection Shin on chest deformity Cervical kyphosis 	 Multilevel stabilization More expansive decompression while providing stabilization via fusion 	 Potential misplaced screws C5 palsy Vertebral artery injury Dural tear Infection
Laminoplasty	• "Tissue-sparing" alterna- tive for spinal cord com- pression	 Inability to tolerate prone position Active posterior infection Chin on chest deformity Kyphosis Cervical instability 	• Posterior elements pre- served	 Limited posterior decompression Late instability Inconsistent relief of neck pain C5 injury Neck pain Reduced range of motion New-onset kyphosis
Combined ACDF and laminectomy with fusion	Significant focal kyphosisPosterior pathologyMultilevel decompressionInstability	 Inability to tolerate prone position Active posterior infection Previous irradiation to posterior neck 	Increased stabilizationIncreased decompression	As above, and in addition: • More difficult technique • Longer operative time • Often requires staging

Table 2.	Characteristics	of the appro	aches in ce	ervical spond	vlotic my	elopathy	$(CSM)^{14}$

ACDF, anterior cervical discectomy and fusion.

Some indications for laminoplasty are OPLL, multilevel (>2 vertebrae) CSM, or congenital spinal stenosis with posterior compression and syringomyelia. Laminoplasty also helps reach the spinal cord in cases of tumors, vascular problems, and functional surgery, in which procedures such as laminectomy are difficult.²⁵ However, laminoplasty should be avoided in patients with cervical kyphosis and significant preoperative axial neck pain.²⁵ Neck pain itself could be a common complication of laminoplasty.²⁵ Nonetheless, Stephens et al.,²⁶ reported that laminoplasty did not lead to worsening axial neck pain in a carefully selected group of myelopathic patients without significant diffuse axial pain preoperatively and appropriate sagittal alignment.

Some of the benefits of laminoplasty include being able to

expand the spinal canal so that it can maintain motion, stability, and spinal cord protection. Laminoplasty also helps to avoid the occurrence of postlaminectomy membrane, which is often caused by laminectomy. The number of dural tear events can also be reduced. Laminoplasty can decrease the risk of degeneration of adjacent segments. If necessary, laminoplasty can be done together with fusion.²⁷

Many laminoplasty techniques and variations have been described, but they all share the principle of expanding the cervical canal and protecting part or all of the posterior elements. Modifications have been made to the cutting site of the lamina or spinous process. More recently proposed techniques include the use of ceramic spacers and titanium miniplates, which can reduce surgical time and improve the safety of the procedure.^{28,29} These newly developed procedures are also intended to maintain the musculature attachments in the paraspinal muscles and the posterior tension band. This approach results in a good range of motion and maintains spinal curvature, reducing the risk of kyphosis. Some of the most recent techniques for laminoplasty are open-door laminoplasty, the sagittal spinous process-splitting technique, and the expansive midline threadwire saw (Tsaw) technique.³⁰ Two of the most common methods for implementing laminoplasty are the open-door and French door techniques. Although various surgical modifications have been suggested, the basic concepts of most procedures are similar to 1 of these 2 techniques.

In the open-door technique, the hinge is created unilaterally; in the French door modification, the hinge is created bilaterally. In the open-door procedure, the opening is made on the opposite lateral mass-laminar junction, while the French door is performed at the midline, providing sufficient space for the spinal cord.³⁰

ANTERIOR VERSUS POSTERIOR APPROACH

The optimal surgical approach in CSM cases is still debated. Obtaining a better understanding of the indications of each procedure will lead to improvements in management options and outcomes. The advantage of the anterior approach is the ability to provide direct decompression of the cervical spine so that the damaged disc can be accessed without disturbing the spinal cord; the incision can be made on the neck, and the neck muscles, trachea, and esophagus can be moved to the side to the access spine, enabling stabilization with arthrodesis and the provision of good axial neck pain relief.³ If compression is mainly anterior and involves only 1 to 2 levels, the anterior approach should be chosen. When more than 2 levels are anteriorly compressed, the complication rate of the anterior approach increases, so that the posterior approach should be considered. Complications of the anterior approach include graft dislocation, pseudarthrosis, the need for postoperative bracing, and loss of motion. A combined approach can also be considered if kyphosis is present. The posterior approach has the advantage of allowing wider decompression.3

Shamji et al.,³¹ in their study of 124 patients with CSM, examined JOA scores, the Nurick scale, and the Neck Disability Index. They concluded that there were no significant differences in the outcome of lordotic patients treated with either the anterior approach or the posterior approach. Kyphotic patients experienced better results when handled with an anterior or combined approach, which was hypothesized as being related to the C2–7 sagittal vertical axis (SVA), calculated as the deviation between the C2 plumb line and the posterior superior end plate of C7.³¹ Another study conducted by Tang et al.³² analyzed 113 patients with cervical stenosis, myelopathy, and kyphosis who had undergone multilevel posterior cervical fusion. They found that disability was most strongly correlated with cervical SVA at a threshold of 40 mm, which can help spine surgeons choose the procedure most likely to yield optimal results in terms of cervical sagittal alignment. Furthermore, Hardacker et al.³³ explained that cervical plumb lines from the odontoid to C7 for all 100 volunteers were distributed in a narrow range (16.8 ± 11.2 mm) anterior to the center of C7.

Hirai et al.³⁴ concluded that the anterior approach with fusion and laminoplasty gave the same outcomes at a 10-year followup. The anterior approach provided better sagittal alignment at a middle-term follow-up at 10 years. However, the anterior approach group had a higher reoperation incidence. In a metaanalysis, Luo et al.³⁵ reviewed 10 studies comparing anterior and posterior approaches for multilevel (> 2 levels) CSM. The study concluded that the anterior approach was associated with a higher 24-month postoperative JOA score and a better recovery rate. Complications such as the reoperation rate, intraoperative blood loss, and operation time and the length of stay were more severe with the anterior approach. In terms of postoperative neurological clinical status, there were no significant differences between the 2 approaches.³⁵

COMBINED APPROACH

In some studies, especially those investigating multilevel CSM, a combined anterior-posterior approach has been proposed as the best solution, either in a single stage or in multiple stages.³⁶ Indications for combined approach include osteotomy for releasing the spine, a high risk of hardware failure (as in elderly people with osteoporosis), and complications of previous procedures.³⁷ The current literature states that same-day surgery is superior in terms of blood loss and length of stay. Determining whether to use a combined approach should include due consideration of decompression, stability, and good cervical alignment. Of note, patients undergoing 2-stage surgery are more prone to complications.³⁸

The following distribution of approaches in CSM procedures has been reported: 51%–60% for the anterior approach, 35% for

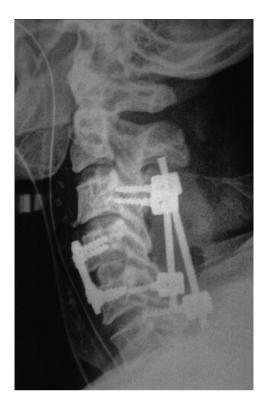

Fig. 3. Postoperative radiograph of a patient who underwent a combined approach.

the posterior approach, and a combined approach in the remaining cases.³⁹ A combined approach is generally used in cases with both ventral and dorsal compression of the thecal sac (Fig. 3) or if a patient with multilevel disease presents with kyphosis.⁴⁰ Fig. 3 depicts the postoperative radiograph of a patient with cervical canal stenosis from C3 to C6 with focal ventral compression at C4-5. This patient underwent anterior cervical discectomy with fusion at C4-5, followed by lateral mass screw fixation and laminectomy from C3 to C6 in the same sitting (one lower screw is in C5 and another at C6 because of fracture of one lateral mass during placement). A combined approach can be chosen in patients with significant ventral and dorsal osteophytic compression that cannot be handled holistically with single anterior or posterior surgery. In patients with severe osteoporosis, those with poor bone quality due to renal disease, or heavy smokers in whom poor bone fusion is anticipated, a combined approach can also be an option. A combined approach can also be considered in patients with significant focal kyphosis, posterior pathology, and multilevel decompression instability.14,40

Song et al.⁴¹ compared a combined approach group and an anterior fusion–alone group, and concluded that the combined approach led to better maintenance of sagittal alignment, a high-

er rate of fusion, a lower incidence of complications, and better clinical outcomes in cases of cervical kyphosis, despite a longer operating time. In patients with an inability to tolerate the prone position, active posterior infection, or previous irradiation to the posterior neck, a combined approach must at least be considered.¹⁴

COMPLICATIONS OF POSTERIOR SURGERY FOR CSM

Yonenobu et al.⁴² reported that patients who underwent laminoplasty demonstrated a significantly lower complication rate than those who underwent corpectomy (7% vs. 29%). As expected, the majority of complications in the corpectomy group were graft-related, including pseudarthrosis, graft displacement, and graft fracture. In the laminoplasty group, the only complications were 3 cases of C5 root paresis, all of which resolved.⁴² Edwards et al.⁴³ also found similar neurological outcomes between the 2 procedures, but again found a much lower complication rate in the laminoplasty group. In their series, the majority of the complications in patients who underwent corpectomy were related to the anterior surgical approach (4 cases of persistent dysphagia, 2 cases of persistent dysphonia).⁴³

Reported complications resulting from posterior surgery of the cervical spine include injury to the spinal cord and nerve roots, complications related to posterior screw fixation or instrumentation, C5 palsy, spring-back closure of lamina, and postlaminectomy kyphosis.⁴⁴

The overall incidence of neurological complications has been reported to be 0.18%,⁴⁵ with a higher rate in cases of severe cervical kyphosis correction (2.6%).⁴⁶ Subaxial lateral mass screws carry a risk of nerve root injury (1.3%) and lateral mass fracture.⁴⁷

Several studies have reviewed the incidence of C5 palsy in relation to posterior cervical surgery. Its incidence is highly variable, but it is important to consider, because it causes significant morbidity for the patient and can lead to dissatisfaction with the outcome of surgery. Factors thought to affect C5 palsy include drift of the cord with stretching of the nerve rootlets, preoperative factors, and aspects of the operative technique such as direct pressure on the nerve roots in the foramina at time of the operation. Yonenobu et al.⁴⁸ reported a 3.4% incidence of early postoperative C5 nerve root deterioration. These injuries are usually motor-dominant, but may also involve sensory and radicular pain. C5 dysfunction can occur immediately to 20 days postoperatively.⁴⁹ Recovery usually takes weeks, months, or as long as 6 years.⁵⁰ According to Pan et al.,⁵¹ foraminotomy and intraoperative neuromonitoring are the 2 main methods used to prevent C5 palsy.

Spring-back closure of the elevated lamina has a reported rate of 40% after laminoplasty.⁵² However, this complication has only been reported with suture fixation, and has yet to be observed in modern screw or plate fixation.⁴⁵

Progressive postoperative kyphosis is one of the main arguments against traditional laminectomy. The incidence of kyphosis deformity after multilevel laminectomy is 20%.⁵³ Laminectomy includes removal of the spinous processes, interspinous and supraspinous ligaments, laminae, and ligamentum flavum and loss of the capsules of the facet joints that comprise the posterior stabilizers. Continuing normal flexion forces result in kyphosis, which develops gradually; for this reason, patients are usually well in the early postoperative period.⁴⁵ Sagittal malalignment and axial neck pain are the main issues regarding postlaminectomy kyphosis, while neurological deficits are rarely encountered. Laminectomy should be avoided in young patients without cervical lordosis, because the posterior facet joints should not be disrupted intraoperatively; instead, fusion should be considered for these patients in the same procedure.45

Other general complications include wound infection, dural tear, and cerebrospinal fluid leak.⁴⁴ The risk of durotomy during laminectomy is 0.3%–13%, and can increase to 18% with revision surgery.⁵⁴

Careful analysis of the bony and vascular anatomy should be done preoperatively, especially when internal fixation is contemplated. In order to prevent postoperative neck pain and delayed kyphosis, posterior muscles and their attachments should be preserved.

When carefully and properly executed, posterior techniques for CSM can be effective with an acceptable rate of complications, and most complications are manageable with adequate preparation.⁴⁴ Current trends include the use of intraoperative CT and computer-assisted navigation systems to improve screw trajectory and reduce screw perforation.

SUCCESS RATES OF POSTERIOR TECHNIQUES FOR CSM

1. Neurological Outcomes

Most of the studies selected reported good improvement in neurological function for all posterior cervical surgical procedures. A comparison of the literature regarding different techniques is presented in Table 3.55-66 It is not possible to state at this time that one technique is superior to others due to variation in the scoring systems been used for these studies, such as the JOA score and the Nurick scale. Study designs have often been disparate. A meta-analysis by Yoon et al. found low-quality evidence for the equivalence of laminectomy and fusion with laminoplasty for this reason.⁶⁷ Heller et al.,⁶⁴ however, found that the improvement tended to be slightly better in the laminoplasty group and that the higher complication rate of laminectomy and fusion favored laminoplasty. Lau et al.63 found that fusion seemed to yield improvements in neurological function, as measured by the Nurick scale, but Lee et al.68 reported that they led to equal results in both loss of lordosis and neurological improvement. Comparing laminectomy to laminoplasty, there is a trend for laminoplasty to be better than traditional laminectomy, but largely equivalent to newer techniques of minimally invasive skip laminectomy.

2. Range of Motion

Chang et al.⁶² demonstrated a significant decrease in ROM in patients who underwent selective laminectomy compared to laminoplasty. Manzano et al.⁶⁵ showed clear evidence that standard laminoplasty resulted in greater preservation of motion than was the case for fusion. However, Otani et al.⁵⁶ reported a statistically significant greater reduction in ROM postoperatively in patients who underwent expansive laminoplasty than in those who underwent selective laminectomy. Yukawa et al.⁵⁸ found no difference in the postoperative loss of ROM between both groups.

Interestingly, other studies have reported conflicting evidence regarding the effect of laminoplasty on ROM. For example, the long-term follow-up study of Hyun et al.⁶⁹ demonstrated evidence of time-dependent loss of ROM at a 5-year follow-up. We speculate that variations in operative technique and patient populations may account for discrepancies in reports regarding loss of neck mobility after laminoplasty. For example, placement of a large amount of graft material on the hinge side in opendoor laminoplasty may promote excessive fusion.

LONG-TERM OUTCOMES OF POSTERIOR SURGERY FOR CSM

Outcomes research following posterior cervical decompression has primarily focused on short-term results, with scarce data regarding long-term clinical and radiographical results. The evidence points to maintained improvements in clinical

Study	Technique	Design	JOA/NDI/Nurick Scale scores	ROM	VAS
Ross and Ross, ⁵⁵ 2018	Minimally invasive laminectomy	Case series, retrospective N = 30	<u>IOA</u> Preop: 12.1 Postop (3 months): 14 Statistically significant difference	N/A	N/A
Otani et al., ⁵⁶ 2009	Partial segmental laminectomy vs. ELAP	Retrospective cohort study	IOA • Laminectomy Preop: 11.1 ± 2.6 5 year: 14.2 ± 1.7 • Laminoplasty Preop: 9.5 ± 3.4 5 year: 12.8 ± 3.1 • Difference not significant	ROM: • Laminectomy Preop: 39.9 ± 14.3 5 -year degrees: 24.8 ± 9.3 • Laminoplasty Preop: 39.8 ± 18.6 5 years: 17.1 ± 16.4 Reduction in ROM > in ELAP group statistically significant, p < 0.005	N/A
Shiraishi, ⁵⁷ 2002	Skip laminectomy, 2-year follow-up	Retrospective cohort N=24	IOA Preop: 9.4 Postop: 14.0	Preop: 38.3 Postop: 36.9	N/A
Yukawa et al., ⁵⁸ 2007	Skip laminectomy vs. laminoplasty	Prospective, randomized controlled trial	<u>IOA</u> • Skip laminectomy Preop: 10.1 Postop: 13.6 • Laminoplasty Preop: 11.1 Postop: 14.4 • Difference not significant	 Skip laminectomy Preop: 43.4±10.4 Postop: 37.2±9.5 Laminoplasty Preop: 49.0±10.7 Postop: 35.8±10.2 Difference not significant 	N/A
Stamates, ⁵⁹ 2017	Cervical lamino- plasty, outcomes at 2 years	Prospective cohort	$\label{eq:static} \begin{array}{l} \underline{\text{Nurick}} \\ \text{Preop: } 3.16 \pm 0.9 \\ \text{Postop: } 1.94 \pm 0.8 \\ \text{Significant difference, } p < 0.05 \end{array}$	N/A	$\begin{array}{l} Preop: 2.84 \pm 1.2\\ Postop: 1.69 \pm 0.9\\ Significant difference, p < 0.05 \end{array}$
Hardman, ⁶⁰ 2009	Laminoplasty vs. laminectomy	Retrospective cohort	Nurick Mean change in Nurick score not signifi- cant, $p < 0.62$ Laminoplasty Rankin scale significantly greater im- provement in laminoplasty group, p < 0.0001	N/A	N/A
Fehlings et al., ⁶¹ 2017	Laminectomy and fusion vs. lamino- plasty	International prospective multicenter	IOA • Laminectomy and fusion Preop: 12.3 Postop: 14.69 • Laminoplasty Preop: 11.52 Postop: 15.01 • Significant difference	N/A	N/A
Chang et al., ⁶² 2017	Selective laminecto- my for CSM, com- parative analysis with laminoplasty		 NDI Laminectomy Preop: 18.3 ± 6.6 Postop: 14.8 ± 7.4 Laminoplasty Preop: 17.9 ± 10.7 Postop: 13.8 ± 4.1 Significant difference 	 Laminectomy Preop: 20±10.76 Postop: 9.91±8.54 Laminoplasty Preop: 17.04±9.19 Postop: 15.05±9.6 Significant difference 	 Laminectomy Preop: 2.8±2.5 Postop: 1.7±2.0 Laminoplasty Preop: 3.4±2.3 Postop: 2.7±1.9 Significant difference

Table 3. Summary of clinical studies evaluating laminectomy versus laminoplasty

(Continued to the next page)

Table 3. Continued

Study	Technique	Design	JOA/NDI/Nurick Scale scores	ROM	VAS
Lau et al., ⁶³ 2017	Laminoplasty vs. laminectomy with posterior spinal fu- sion for multilevel CSM	Retrospective cohort	Nurick• LaminectomyPreop: 2.1 ± 1.3 Postop: 0.9 ± 1.3 • LaminoplastyPreop: 2.1 ± 1.4 Postop: 1.4 ± 1.5 • Significant difference	N/A	 Laminectomy Preop: 6.9 ± 2.4 Postop: 1.1 ± 2.5 Laminoplasty Preop: 5.6 ± 2.6 Postop: 1.0 ± 2.2 Significant difference
Heller et al., ⁶⁴ 2001	Laminoplasty vs. laminectomy and fusion for multi- level cervical my- elopathy	Retrospective cohort	Nurick • Laminectomy Preop: 2.2 Postop: 1.5 • Laminoplasty Preop: 2.3 Postop: 1.1 • Difference not significant	N/A	N/A
Manzano et al., ⁶⁵ 2012	A prospective, ran- domized trial comparing ex- pansile cervical laminoplasty and cervical laminec- tomy and fusion for multilevel cer- vical myelopathy	Prospective randomized trial	 Laminectomy and fusion Preop: 12.57 ± 1.09 Postop: 13.57 ± 1.02 Laminoplasty Preop: 12.37 ± 1.2 Postop: 14.25 ± 0.96 Difference not significant Significant difference in Nurick grade for ECL group (preop vs. postop) 	Significant decrease in ROM in laminectomy/ fusion group 75% reduction in CLF vs. 20% reduction in lamino- plasty group	
Du et al., ⁶⁶ 2013	Long-term impacts of different poste- rior operations on curvature, neurological recovery, and axial symptoms for multilevel cervical degenerative myelopathy	Retrospective cohort	$\frac{IOA}{Preop: 8.10 \pm 1.18}$ • Laminectomy Preop: 8.10 ± 1.18 Postop: 13.07 ± 1.23 • Laminoplasty Preop: 8.08 ± 1.13 Postop: 13.97 ± 1.28 • Laminectomy+lateral mass Preop: 8.16 ± 1.11 Postop 14.31 ± 1.33 Statistically significant differences be- tween preop and final follow-up JOA scores in each group (p < 0.001) and in final follow-up JOA scores among the 3 groups (F = 7.81, p < 0.001). No significant difference in preop JOA scores among the 3 groups and in fi- nal follow-up JOA scores between the LP and LCS groups.	ROM	N/A

JOA, Japanese Orthopaedic Association; NDI, neck disability index; ROM, range of motion; VAS, visual analogue scale; Preop, preoperative; Postop, postoperative; ELAP, expansive open-door laminoplasty; N/A, not available; ECL, expansile cervical laminoplasty; CLF, cervical laminectomy and fusion.

outcome measurements, with trends towards worsening radiographic outcomes. Hyun et al.⁶⁹ reported outcomes following unilateral open-door laminoplasty with a minimum follow-up of 5 years. They demonstrated a time-dependent continued loss of ROM after laminoplasty, along with maintained improvement in JOA scores at the final follow-up. Motosuneya et al.⁷⁰ demonstrated a similar time-dependent loss of ROM after laminoplasty, along with maintained clinical outcome scores at a 10year follow-up. They noted greater loss in the ROM of patients with OPLL than in those with CSM, which is in keeping with the findings of Hyun et al., who also reported a statistically significantly greater loss of ROM in patients with OPLL at the final follow-up.

WFNS SPINE COMMITTEE RECOMMENDATIONS

1. Rationale for Selection of the Surgical Approach

- Several factors should be considered for selection of the surgical approach in patients with CSM: sagittal curvature, the location of the compressive pathology, the number of levels involved, and the patient's comorbidities.
- Posterior surgical decompression is an effective technique for improving the neurological function of patients with CSM.
- Posterior surgical techniques for CSM include laminectomy alone, laminectomy with fusion, and laminoplasty. These techniques are often used if there are 3 or more levels of anterior compression. However, in cases with significant posterior compression at 1 or 2 levels, posterior decompressive surgery is mandatory.
- The relative merit of various posterior decompression techniques has not been clearly determined. In cases of kyphosis—especially flexible kyphosis—laminectomy and posterior fixation with fusion should be chosen. However, in rigid kyphosis, anterior surgery combined with posterior decompression is preferred. In cases with preserved lordosis, laminoplasty is a good option. Patients with severe axial neck pain should not be candidates for laminoplasty. However, for some cases that fall into a gray zone, such as straightened cervical spine, we are not certain which approach is better.
- A combined approach should be chosen in patients with significant ventral and dorsal osteophytic compression that cannot be handled holistically with single anterior or posterior surgery.
- Multiple factors must be taken into account when deciding on the appropriate operation for a particular patient. Surgeons need to tailor their preoperative discussion to ensure that patients are aware of these facts.

2. Complications of Posterior Surgery for CSM

• Complications resulting from posterior surgery for CSM include injury to the spinal cord and nerve roots, implant-related complications, C5 palsy, spring-back closure of lamina after laminoplasty, and postlaminectomy kyphosis.

3. Success Rate of Posterior Surgery for CSM

• Comparing laminectomy to laminoplasty, laminoplasty tends to be better than traditional laminectomy, but largely equivalent to newer techniques of minimally invasive skip laminectomy.

4. Future Directions

- Further research is needed on the cost-to-benefit analysis of various surgical approaches, the comparative efficacy of surgical approaches using various techniques, and long-term outcomes, as current knowledge is deficient in this regard. Therefore, continued research into the outcomes of cervical spine surgery is essential.
- Since randomized controlled studies are very difficult to conduct in the field of spine surgery, prospective registries with long-term follow-up will be important for future decisions.

CONCLUSION

The posterior approach to cervical spine decompression for CSM is an effective technique for improving patients' neurological function. The relative merits of techniques such as laminectomy, laminectomy with fusion, laminoplasty, or less invasive skip laminectomy have not been determined. In cases of kyphosis, laminectomy and posterior fixation with fusion should be chosen. In cases with preserved lordosis, laminoplasty should be performed. However, in cases that fall into a gray zone, such as straightened cervical spine, we are not certain which approach is better. A combined approach (posterior and anterior approach) should be chosen for significant ventral and dorsal osteophytic compressions that cannot be handled holistically with single anterior or posterior surgery. Multiple factors must be taken into account when deciding on the appropriate operation for a particular patient. Surgeons need to tailor their preoperative discussion to ensure that patients are aware of these facts.

CONFLICT OF INTEREST

The authors have nothing to disclose.

REFERENCES

1. Singh A, Tetreault L, Casey A, et al. A summary of assessment tools for patients suffering from cervical spondylotic myelopathy: a systematic review on validity, reliability and responsiveness. Eur Spine J 2015;24 Suppl 2:209-28.

- 2. Nouri A, Tetreault L, Singh A, et al. Degenerative cervical myelopathy: epidemiology, genetics, and pathogenesis. Spine (Phila Pa 1976) 2015;40:E675-93.
- 3. Klineberg E. Cervical spondylotic myelopathy: a review of the evidence. Orthop Clin North Am 2010;41:193-202.
- Lad SP, Patil CG, Berta S, et al. National trends in spinal fusion for cervical spondylotic myelopathy. Surg Neurol 2009; 71:66-9.
- 5. Wu JC, Ko CC, Yen YS, et al. Epidemiology of cervical spondylotic myelopathy and its risk of causing spinal cord injury: a national cohort study. Neurosurg Focus 2013;35:E10.
- 6. Boogaarts HD, Bartels RH. Prevalence of cervical spondylotic myelopathy. Eur Spine J 2015;24 Suppl 2:139-41.
- Ono K, Ebara S, Fuji T, et al. Myelopathy hand. New clinical signs of cervical cord damage. J Bone Joint Surg Br 1987;69: 215-9.
- 8. Lawrence BD, Brodke DS. Posterior surgery for cervical myelopathy: indications, techniques, and outcomes. Orthop Clin North Am 2012;43:29-40, vii-viii.
- 9. Bridges KJ, Simpson LN, Bullis CL, et al. Combined laminoplasty and posterior fusion for cervical spondylotic myelopathy treatment: a literature review. Asian Spine J 2018;12:446-58.
- Fujiyoshi T, Yamazaki M, Kawabe J, et al. A new concept for making decisions regarding the surgical approach for cervical ossification of the posterior longitudinal ligament: the Kline. Spine (Phila Pa 1976) 2008;33:E990-3.
- Taniyama T, Hirai T, Yamada T, et al. Modified K-line in magnetic resonance imaging predicts insufficient decompression of cervical laminoplasty. Spine (Phila Pa 1976) 2013; 38:496-501.
- 12. Rhee JM, Basra S. Posterior surgery for cervical myelopathy: laminectomy, laminectomy with fusion, and laminoplasty. Asian Spine J 2008;2:114-26.
- 13. Liu JK, Das K. Posterior fusion of the subaxial cervical spine: indications and techniques. Neurosurg Focus 2001;10:E7.
- Bakhsheshian J, Mehta VA, Liu JC. Current diagnosis and management of cervical spondylotic myelopathy. Global Spine J 2017;7:572-86.
- 15. Zhu B, Xu Y, Liu X, et al. Anterior approach versus posterior approach for the treatment of multilevel cervical spondylotic myelopathy: a systemic review and meta-analysis. Eur Spine J 2013;22:1583-93.
- 16. Kavanagh RG, Butler JS, O'Byrne JM, et al. Operative techniques for cervical radiculopathy and myelopathy. Adv Or-

thop 2012;2012:794087.

- Lin Q, Zhou X, Wang X, et al. A comparison of anterior cervical discectomy and corpectomy in patients with multilevel cervical spondylotic myelopathy. Eur Spine J 2012;21:474-81.
- Yalamanchili PK, Vives MJ, Chaudhary SB. Cervical spondylotic myelopathy: factors in choosing the surgical approach. Adv Orthop 2012;2012:783762.
- Alimi M, Njoku I, Hofstetter CP, et al. Anterior cervical discectomy and fusion (ACDF): comparison between zero profile implants and anterior cervical plate and spacer. Cureus 2016;8:e573.
- 20. Zeng J, Duan Y, Yang Y, et al. Anterior corpectomy and reconstruction using dynamic cervical plate and titanium mesh cage for cervical spondylotic myelopathy: a minimum 5-year follow-up study. Medicine (Baltimore) 2018;97:e9724.
- 21. Jain A, Rustagi T, Prasad G, et al. Does segmental kyphosis affect surgical outcome after a posterior decompressive laminectomy in multisegmental cervical spondylotic myelopathy? Asian Spine J 2017;11:24-30.
- 22. Kim P, Murata H, Kurokawa R, et al. Myoarchitectonic spinolaminoplasty: efficacy in reconstituting the cervical musculature and preserving biomechanical function. J Neurosurg Spine 2007;7:293-304.
- 23. Laiginhas AR, Silva PA, Pereira P, et al. Long-term clinical and radiological follow-up after laminectomy for cervical spondylotic myelopathy. Surg Neurol Int 2015;6:162.
- 24. Hirabayashi K, Watanabe K, Wakano K, et al. Expansive open-door laminoplasty for cervical spinal stenotic myelopathy. Spine (Phila Pa 1976) 1983;8:693-9.
- 25. Ghasemi AA, Behfar B. Outcome of laminoplasty in cervical spinal cord injury with stable spine. Asian J Neurosurg 2016;11:282-6.
- 26. Stephens BF, Rhee JM, Neustein TM, et al. Laminoplasty does not lead to worsening axial neck pain in the properly selected patient with cervical myelopathy: a comparison with laminectomy and fusion. Spine (Phila Pa 1976) 2017;42:1844-50.
- 27. Takayasu M, Hara M, Yamauchi K, et al. Transarticular screw fixation in the middle and lower cervical spine. Technical note. J Neurosurg 2003;99(1 Suppl):132-6.
- 28. Jin SW, Kim SH, Kim BJ, et al. Modified open-door laminoplasty using hydroxyapatite spacers and miniplates. Korean J Spine 2014;11:188-94.
- 29. Tani S, Suetsua F, Mizuno J, et al. New titanium spacer for cervical laminoplasty: initial clinical experience. Technical

note. Neurol Med Chir (Tokyo) 2010;50:1132-6.

- Park AE, Heller JG. Cervical laminoplasty: use of a novel titanium plate to maintain canal expansion--surgical technique. J Spinal Disord Tech 2004;17:265-71.
- 31. Shamji MF, Mohanty C, Massicotte EM, et al. The association of cervical spine alignment with neurologic recovery in a prospective cohort of patients with surgical myelopathy: analysis of a series of 124 cases. World Neurosurg 2016;86: 112-9.
- 32. Tang JA, Scheer JK, Smith JS, et al. The impact of standing regional cervical sagittal alignment on outcomes in posterior cervical fusion surgery. Neurosurgery 2015;76 Suppl 1:S14-21.
- Hardacker JW, Shuford RF, Capicotto PN, et al. Radiographic standing cervical segmental alignment in adult volunteers without neck symptoms. Spine (Phila Pa 1976) 1997;22:1472-80.
- 34. Hirai T, Yoshii T, Sakai K, et al. Long-term results of a prospective study of anterior decompression with fusion and posterior decompression with laminoplasty for treatment of cervical spondylotic myelopathy. J Orthop Sci 2018;23:32-8.
- Luo J, Cao K, Huang S, et al. Comparison of anterior approach versus posterior approach for the treatment of multilevel cervical spondylotic myelopathy. Eur Spine J 2015;24:1621-30.
- 36. Li X, Jiang L, Liu Z, et al. Different approaches for treating multilevel cervical spondylotic myelopathy: a retrospective study of 153 cases from a single spinal center. PLoS One 2015;10:e0140031.
- Joaquim AF, Ghizoni E, Tedeschi H, et al. Management of degenerative cervical myelopathy - an update. Rev Assoc Med Bras (1992) 2016;62:886-94.
- 38. Bram R, Fiore S, Labiak JJ, et al. Combined anterior-posterior decompression and fusion for cervical spondylotic myelopathy. Am J Orthop (Belle Mead NJ) 2017;46:E97-104.
- 39. Ghogawala Z, Coumans JV, Benzel EC, et al. Ventral versus dorsal decompression for cervical spondylotic myelopathy: surgeons' assessment of eligibility for randomization in a proposed randomized controlled trial: results of a survey of the Cervical Spine Research Society. Spine (Phila Pa 1976) 2007;32:429-36.
- 40. Muthukumar N. Surgical management of cervical spondylotic myelopathy. Neurol India 2012;60:201-9.
- 41. Song KJ, Johnson JS, Choi BR, et al. Anterior fusion alone compared with combined anterior and posterior fusion for the treatment of degenerative cervical kyphosis. J Bone Joint

Surg Br 2010;92:1548-52.

- 42. Yonenobu K, Hosono N, Iwasaki M, et al. Laminoplasty versus subtotal corpectomy. A comparative study of results in multisegmental cervical spondylotic myelopathy. Spine (Phila Pa 1976) 1992;17:1281-4.
- Edwards CC 2nd, Heller JG, Murakami H. Corpectomy versus laminoplasty for multilevel cervical myelopathy: an independent matched-cohort analysis. Spine (Phila Pa 1976) 2002;27:1168-75.
- 44. Cheung JP, Luk KD. Complications of anterior and posterior cervical spine surgery. Asian Spine J 2016;10:385-400.
- 45. Currier BL. Neurological complications of cervical spine surgery: C5 palsy and intraoperative monitoring. Spine (Phila Pa 1976) 2012;37:E328-34.
- 46. Hojo Y, Ito M, Abumi K, et al. A late neurological complication following posterior correction surgery of severe cervical kyphosis. Eur Spine J 2011;20:890-8.
- 47. Katonis P, Papadakis SA, Galanakos S, et al. Lateral mass screw complications: analysis of 1662 screws. J Spinal Disord Tech 2011;24:415-20.
- Yonenobu K, Hosono N, Iwasaki M, et al. Neurologic complications of surgery for cervical compression myelopathy. Spine (Phila Pa 1976) 1991;16:1277-82.
- 49. Uematsu Y, Tokuhashi Y, Matsuzaki H. Radiculopathy after laminoplasty of the cervical spine. Spine (Phila Pa 1976) 1998; 23:2057-62.
- 50. Satomi K, Nishu Y, Kohno T, et al. Long-term follow-up studies of open-door expansive laminoplasty for cervical stenotic myelopathy. Spine (Phila Pa 1976) 1994;19:507-10.
- 51. Pan FM, Wang SJ, Ma B, et al. C5 nerve root palsy after posterior cervical spine surgery. J Orthop Surg (Hong Kong) 2017;25:2309499016684502.
- 52. Mochida J, Nomura T, Chiba M, et al. Modified expansive open-door laminoplasty in cervical myelopathy. J Spinal Disord 1999;12:386-91.
- 53. Kaptain GJ, Simmons NE, Replogle RE, et al. Incidence and outcome of kyphotic deformity following laminectomy for cervical spondylotic myelopathy. J Neurosurg 2000;93(2 Suppl):199-204.
- 54. Epstein NE, Hollingsworth R. Anterior cervical micro-dural repair of cerebrospinal fluid fistula after surgery for ossification of the posterior longitudinal ligament. Technical note. Surg Neurol 1999;52:511-4.
- 55. Ross MN, Ross DA. Minimally invasive cervical laminectomy for cervical spondylotic myelopathy. Clin Spine Surg 2018;31:331-8.

- 56. Otani K, Sato K, Yabuki S, et al. A segmental partial laminectomy for cervical spondylotic myelopathy: anatomical basis and clinical outcome in comparison with expansive open-door laminoplasty. Spine (Phila Pa 1976) 2009;34:268-73.
- 57. Shiraishi T. Skip laminectomy--a new treatment for cervical spondylotic myelopathy, preserving bilateral muscular at-tachments to the spinous processes: a preliminary report. Spine J 2002;2:108-15.
- 58. Yukawa Y, Kato F, Ito K, et al. Laminoplasty and skip laminectomy for cervical compressive myelopathy: range of motion, postoperative neck pain, and surgical outcomes in a randomized prospective study. Spine (Phila Pa 1976) 2007; 32:1980-5.
- Stamates MM, Cui MX, Roitberg BZ. Clinical outcomes of cervical laminoplasty: results at two years. Neurosurgery 2017;80:934-41.
- 60. Hardman J, Graf O, Kouloumberis PE, et al. Clinical and functional outcomes of laminoplasty and laminectomy. Neurol Res 2010;32:416-20.
- 61. Fehlings MG, Santaguida C, Tetreault L, et al. Laminectomy and fusion versus laminoplasty for the treatment of degenerative cervical myelopathy: results from the AOSpine North America and International prospective multicenter studies. Spine J 2017;17:102-8.
- Chang H, Kim C, Choi BW. Selective laminectomy for cervical spondylotic myelopathy: a comparative analysis with laminoplasty technique. Arch Orthop Trauma Surg 2017; 137:611-6.
- 63. Lau D, Winkler EA, Than KD, et al. Laminoplasty versus

laminectomy with posterior spinal fusion for multilevel cervical spondylotic myelopathy: influence of cervical alignment on outcomes. J Neurosurg Spine 2017;27:508-17.

- 64. Heller JG, Edwards CC 2nd, Murakami H, et al. Laminoplasty versus laminectomy and fusion for multilevel cervical myelopathy: an independent matched cohort analysis. Spine (Phila Pa 1976) 2001;26:1330-6.
- 65. Manzano GR, Casella G, Wang MY, et al. A prospective, randomized trial comparing expansile cervical laminoplasty and cervical laminectomy and fusion for multilevel cervical myelopathy. Neurosurgery 2012;70:264-77.
- 66. Du W, Wang L, Shen Y, et al. Long-term impacts of different posterior operations on curvature, neurological recovery and axial symptoms for multilevel cervical degenerative myelopathy. Eur Spine J 2013;22:1594-602.
- 67. Yoon ST, Hashimoto RE, Raich A, et al. Outcomes after laminoplasty compared with laminectomy and fusion in patients with cervical myelopathy: a systematic review. Spine (Phila Pa 1976) 2013;38(22 Suppl 1):S183-94.
- Lee CH, Lee J, Kang JD, et al. Laminoplasty versus laminectomy and fusion for multilevel cervical myelopathy: a metaanalysis of clinical and radiological outcomes. J Neurosurg Spine 2015;22:589-95.
- Hyun SJ, Riew KD, Rhim SC. Range of motion loss after cervical laminoplasty: a prospective study with minimum 5-year follow-up data. Spine J 2013;13:384-90.
- Motosuneya T, Maruyama T, Yamada H, et al. Long-term results of tension-band laminoplasty for cervical stenotic myelopathy: a ten-year follow-up. J Bone Joint Surg Br 2011; 93:68-72.